VE NY



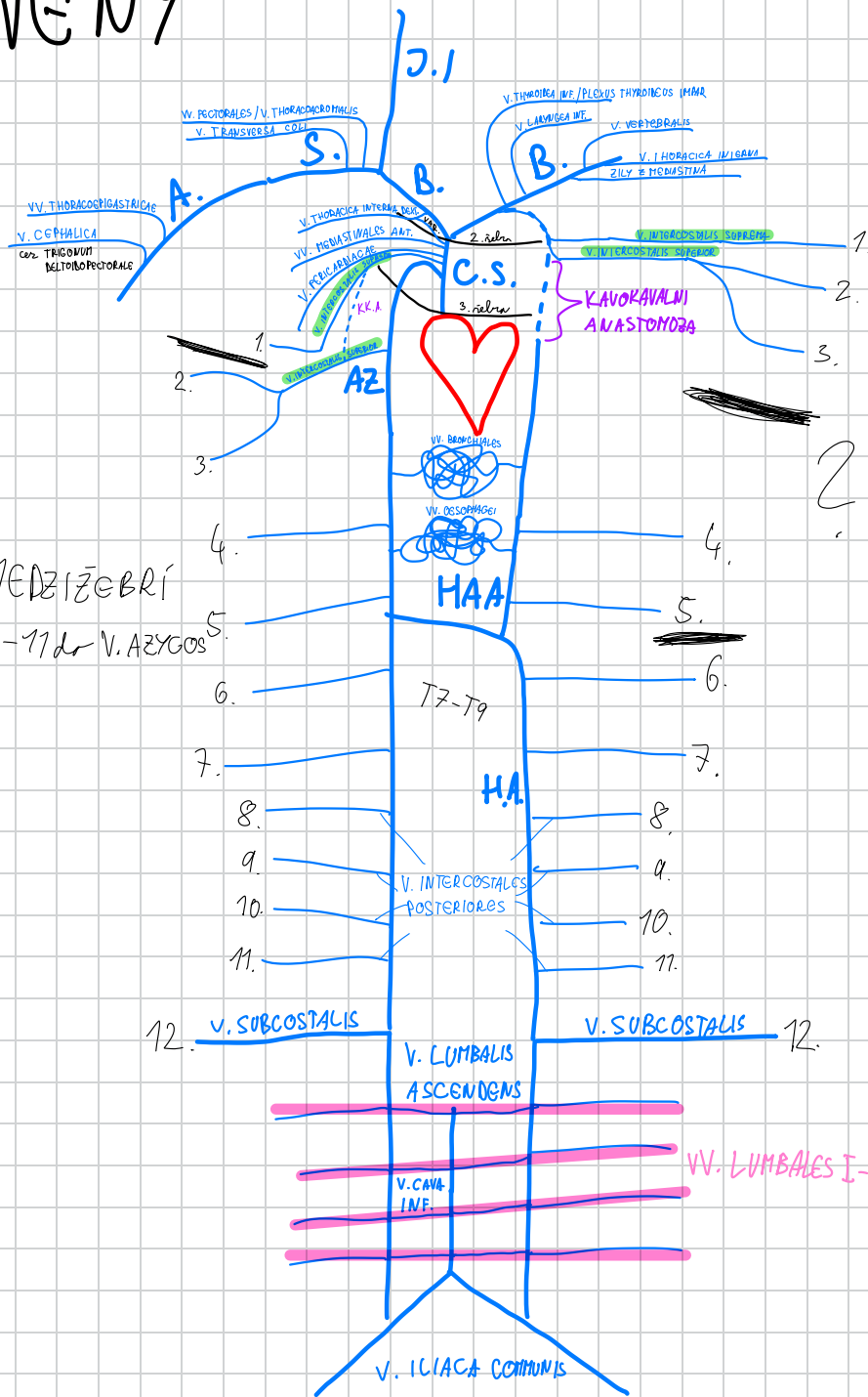

MEDZIŽEBRÍ

2-77 do V. AZYGOS

2. RANDOM
AKO CHCU
TAK IDU

S. THORACICUM BRANCA

7 SULCUS VENAЕ CAVAE INFERIORIS

S. SUPRARENALIS

S. RENALIS

SEGMENTUM, INFRARENALIS



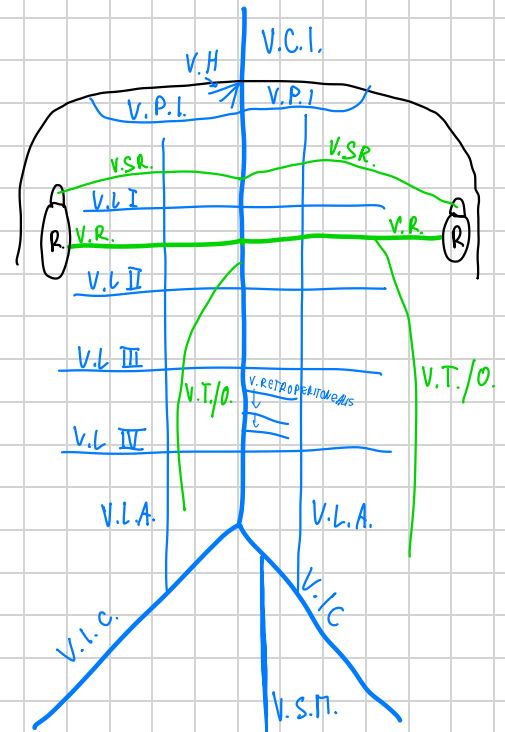

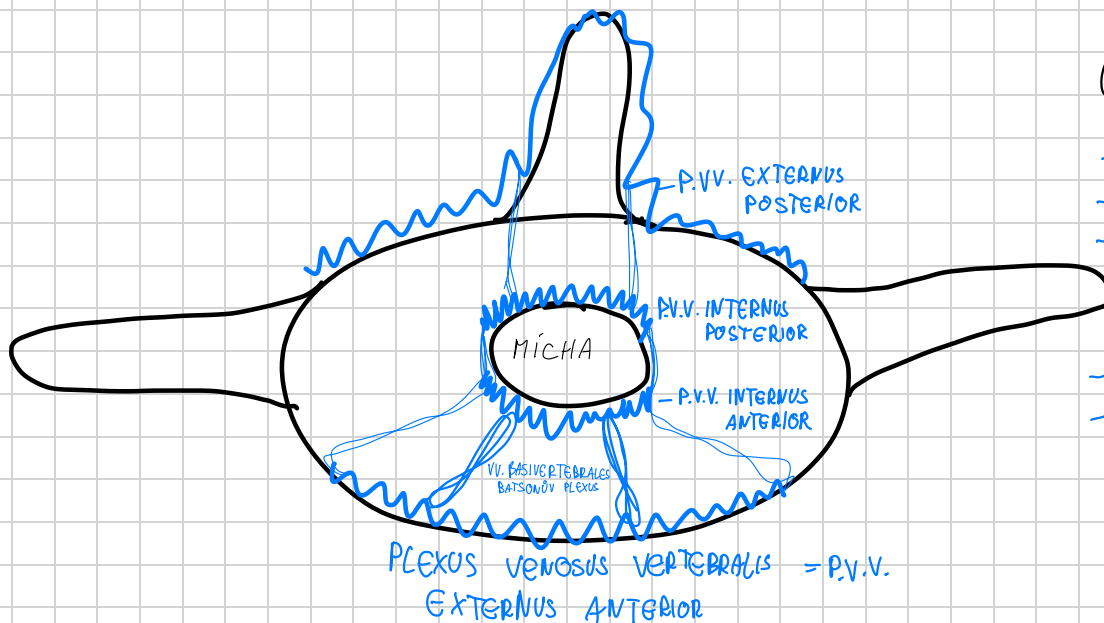

ОАТок:

- V. VERTEBRALIS
- V. CERVICALIS PROFUNDA
- VV. INTERCOSTALES SUPRMEG/
SUPERIOR/POSTERIOR → V. AZYGOS
V. HEMIAZYGOS
- VV. LUMBALIS/L. COLOMBALIS
- VV. SACRALES LAT./MEDIANA.